Nodular collection of smooth muscle bundles



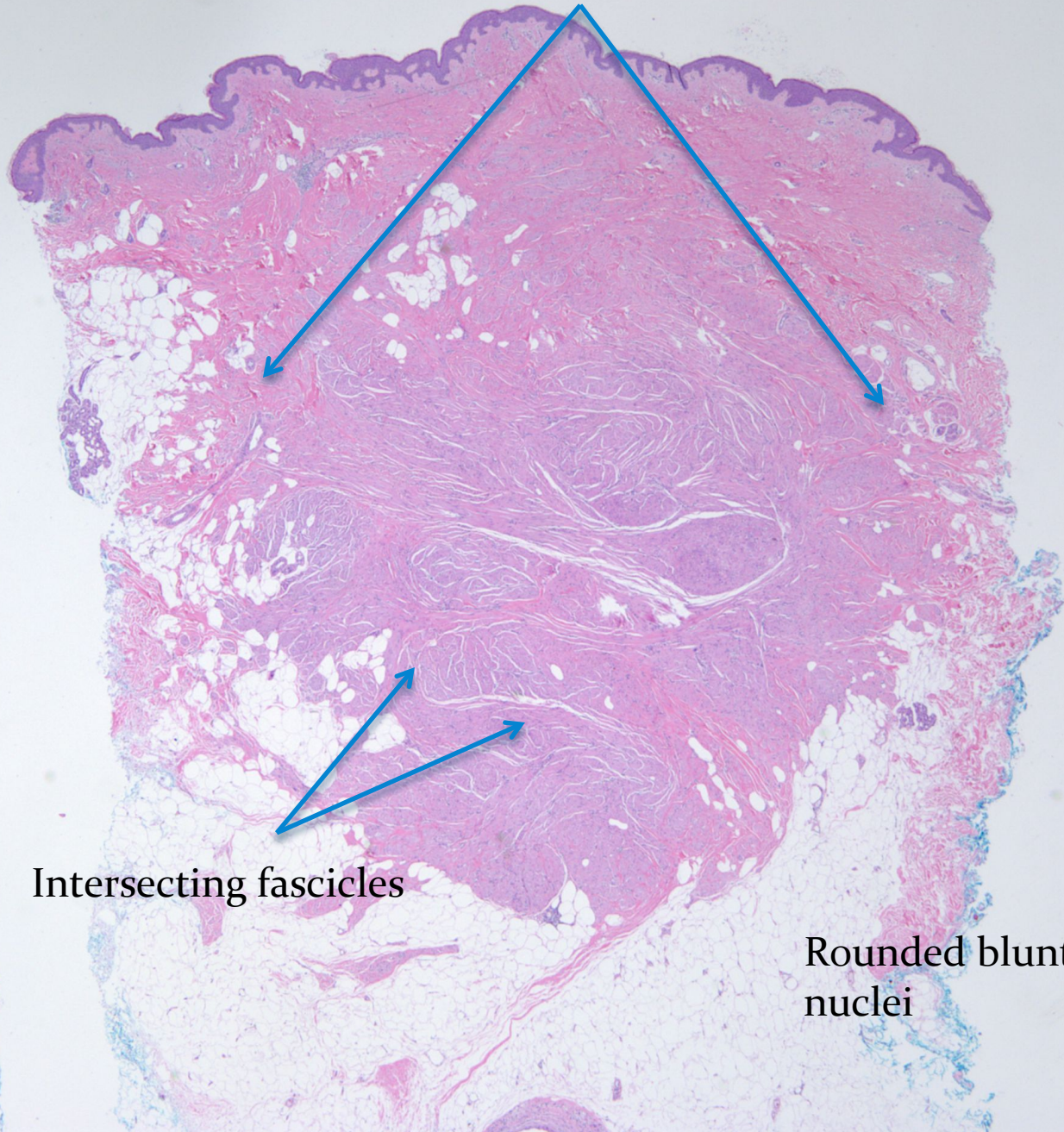

Intersecting fascicles

Rounded blunt  
nuclei

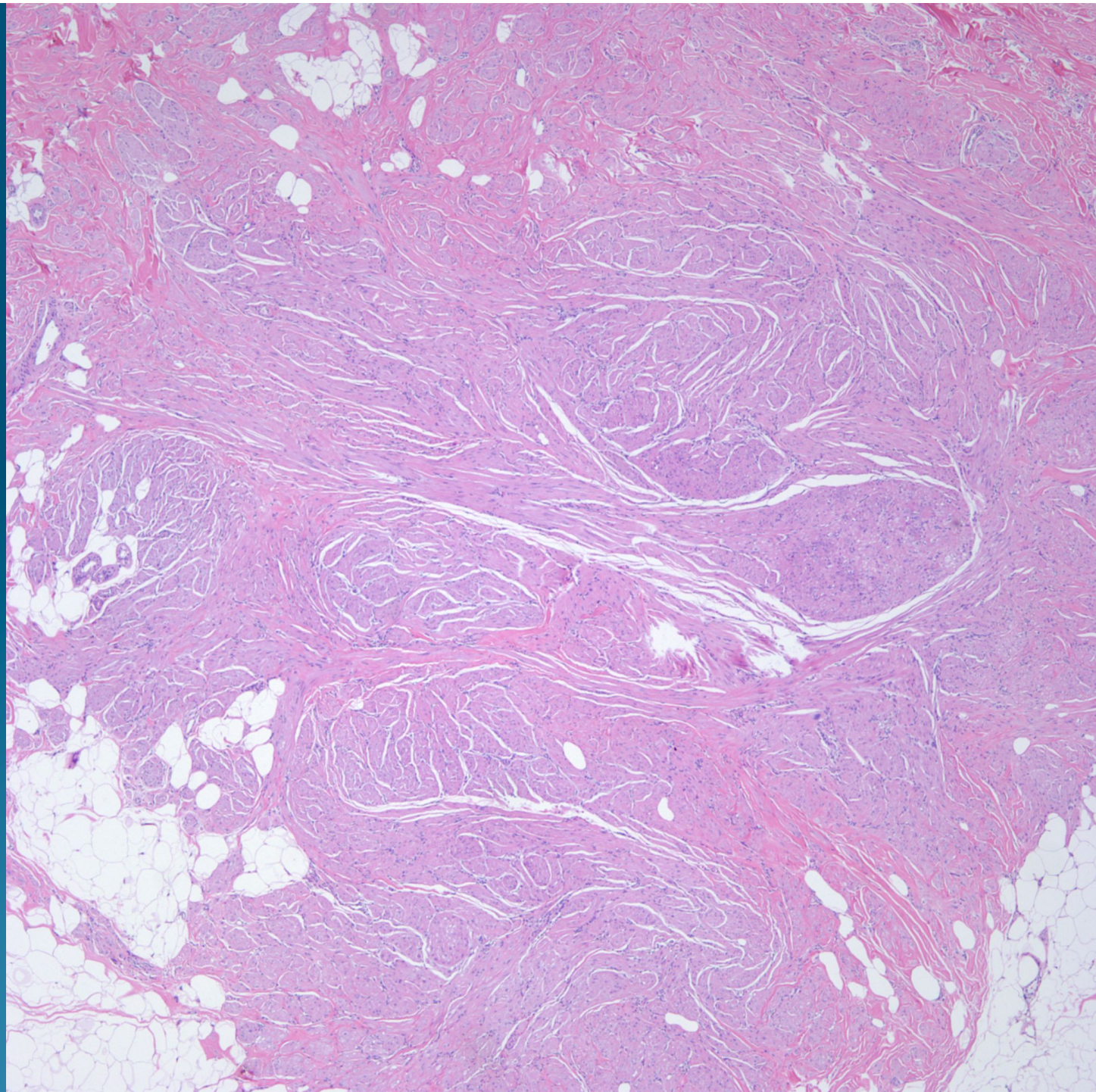

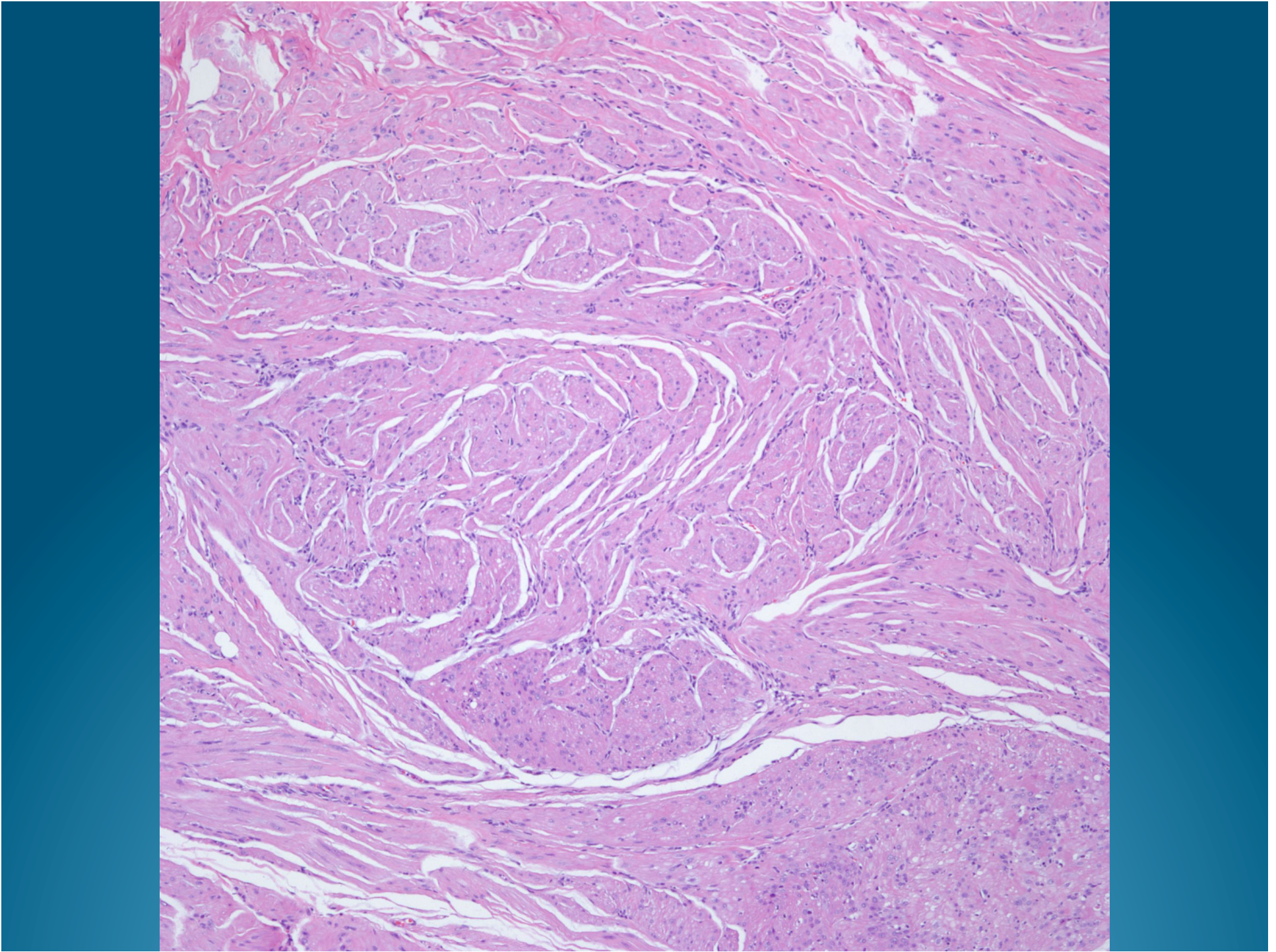

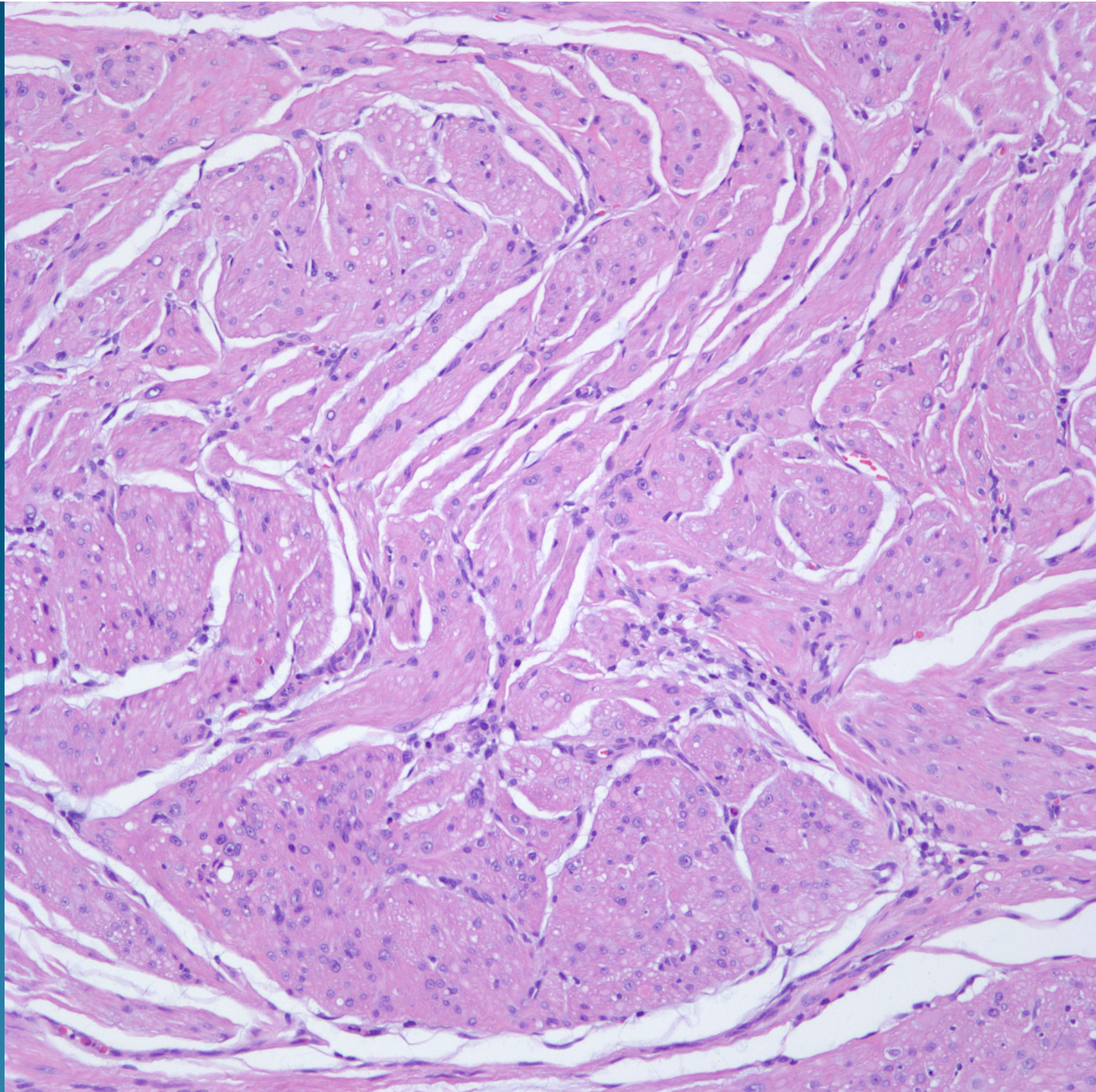

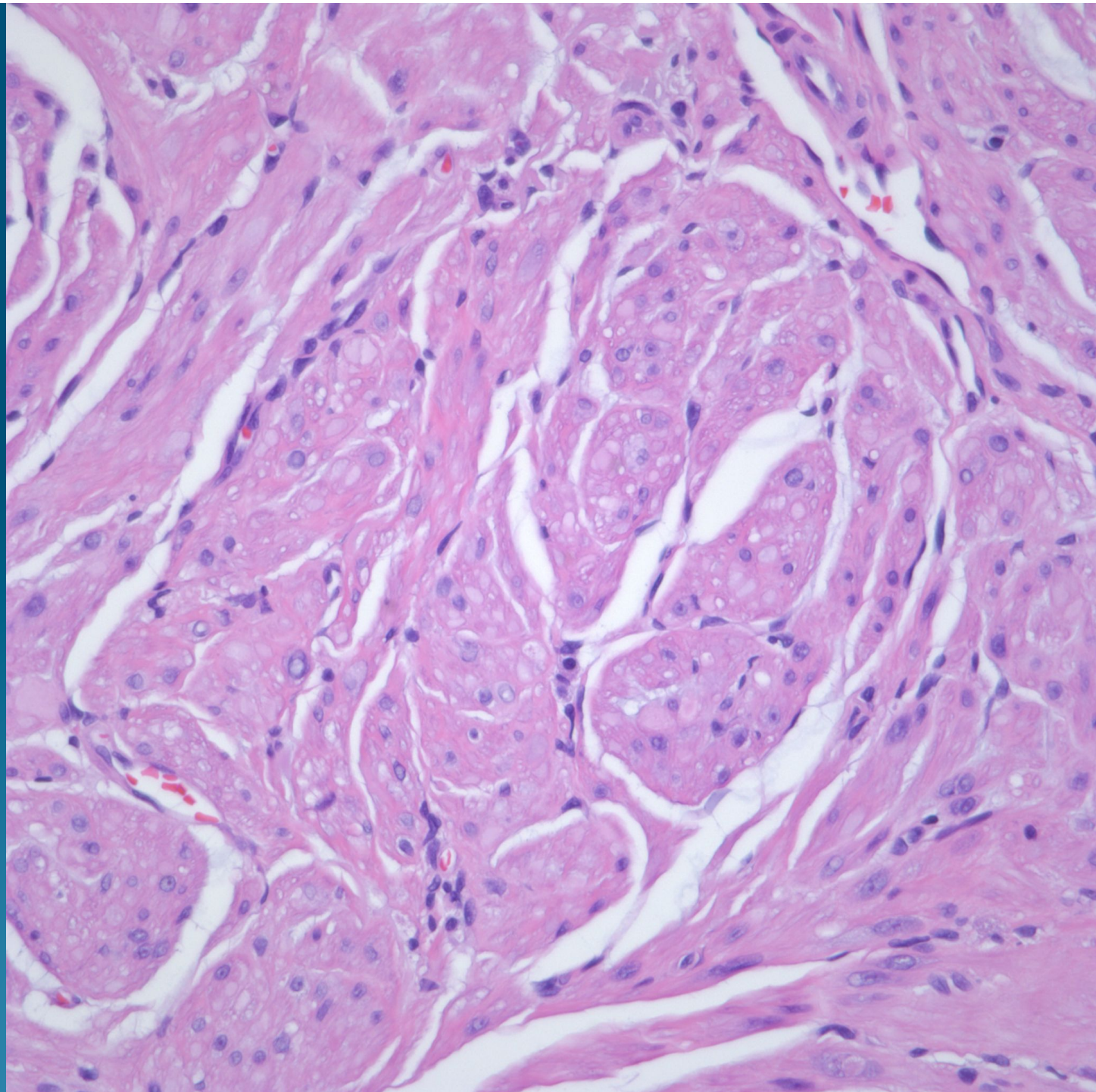

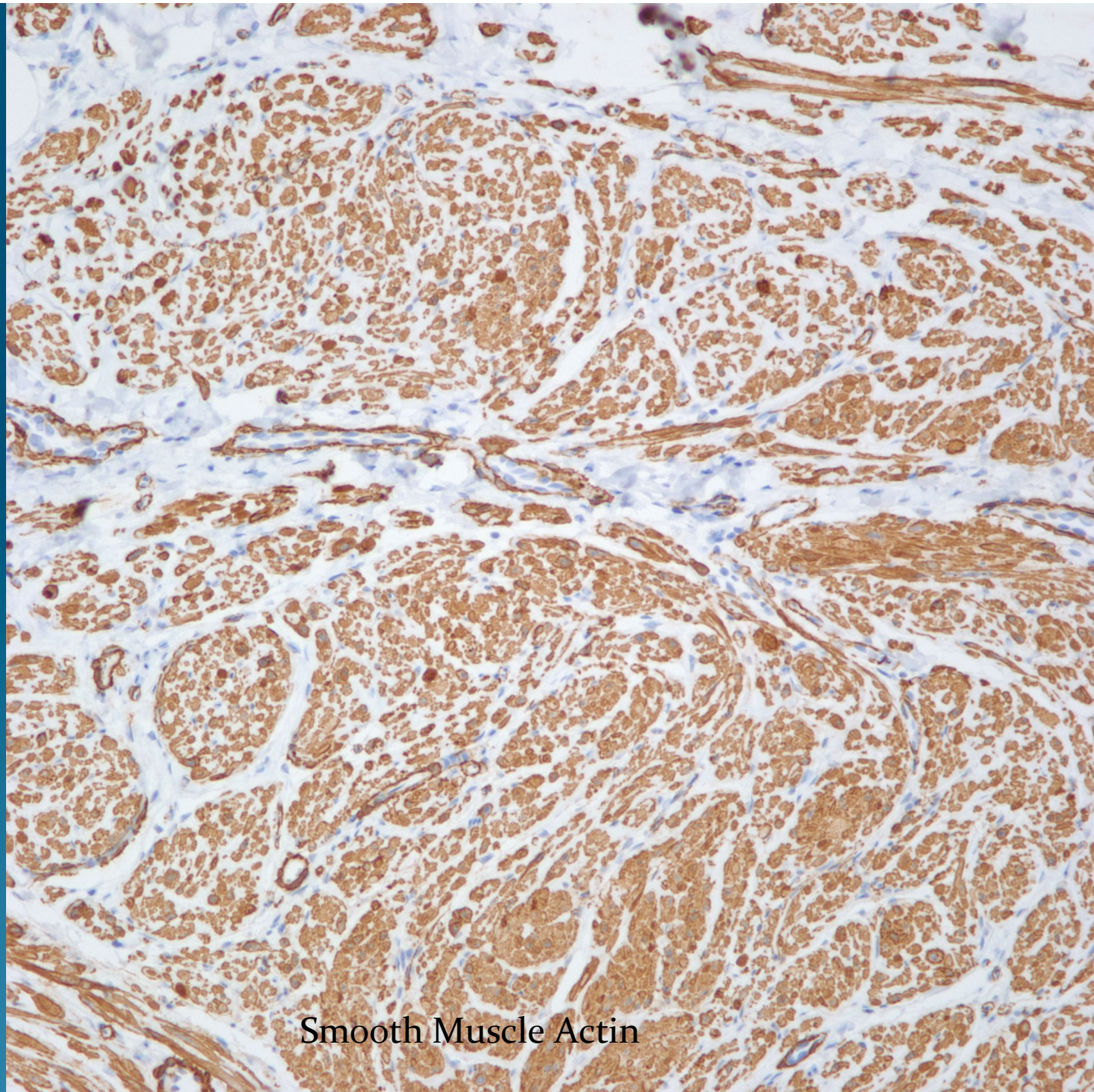

Smooth Muscle Actin

# Cutaneous Leiomyoma



